Heart

The diagrams below depict cross sections of the heart. Draw or make note of abnormalities or other findings on the appropriate diagram.



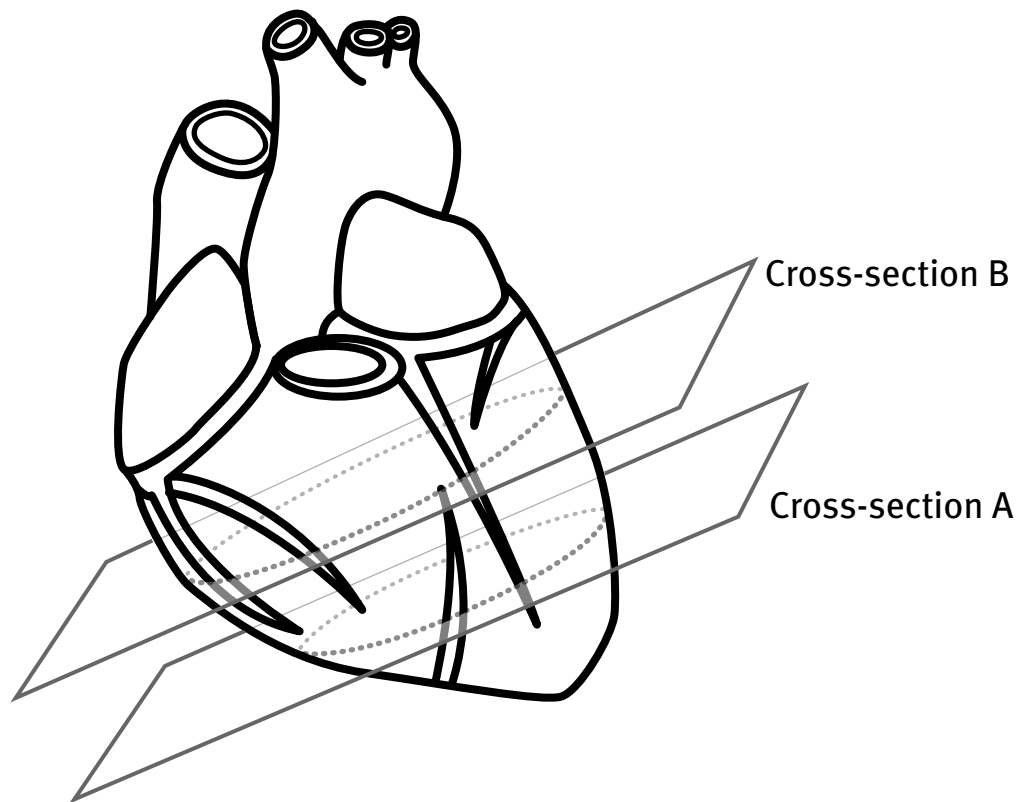

Cross-section A



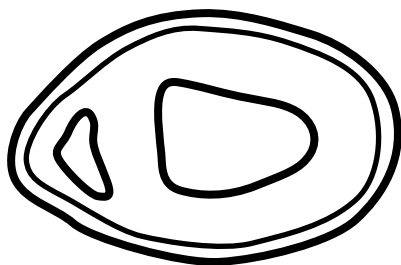

Cross-section B

